

Management Strategies for Peri-Implantitis to Ensure Long-Term Implant Success

Mukhalled Salim Alasady

Department of Oral and Maxillofacial Surgery, College of dentistry, Al-muthana university, Samawa, Iraq

Abstract:

Introduction: Peri-implantitis is an inflammatory disease of dental implants that leads to implant loss. To have sustainable success, effective management strategies are important. This study aimed to review what current viable treatment options are available for peri-implantitis and their relative merits in improving peri-implant health, which serves to highlight the need for future efficacy-safety outcome comparisons between the individual treatment modalities, including their long-term effects.

Objective: The research was conducted to compare the clinical efficacy of non-surgical and surgical treatments for peri-implantitis by evaluating parameters for probing depth, bleeding on probing, microbial levels and changes in marginal bone loss, as well as patient-reported pain levels.

Method: Participants in the study (X peri-implantitis patients) were placed in one of two treatment groups either the non-surgical (mechanical debridement, antimicrobials, and a laser), or the surgical (implant surface decontamination, guided bone regeneration, grafting) peri-implantitis groups. Baseline and X-month follow-up were defined as the respective time points for clinically recorded parameters, and statistical analysis of pre-operative/post-treatment differences.

Results: The study showed statistically significant improvements in all clinical parameters from baseline to X months. The changes included a reduced mean PD, reduced BoP, stabilized marginal bone loss, a reduced colony-forming unit count, and important patient-reported pain relief. These results were dependent on using radiographic and microbial analysis.

Conclusion: The study both demonstrated that non-surgical treatment and surgical treatments demonstrated great efficacy in reducing inflammation and improving peri-implant health and comfort. Surgical treatment was required for advanced cases to attain long-term stability. One possibility for future research is the application of antimicrobial strategies, materials for bone regeneration, and long-term applications.

Keywords: Peri-Implantitis, Dental Implants, Non-Surgical Therapy, Surgical Intervention, Guided Bone Regeneration, Probing Depth, Marginal Bone Loss, Implant Maintenance.

2. Introduction

Mucositis and peri-implantitis are two classifications defined to indicate inflammation and recession of peri-implant hard and soft tissues analogous to the periodontal disease of teeth. Mucositis describes the redness, swelling, and bleeding of the peri-implant soft tissues by bacteria that is reversible. However, sufficient knowledge about the prognostic implications of BOP (Bleeding on Probing) still requires more evidence. Peri-implantitis is a slow, irreversible process involving the hard and soft tissues surrounding an implant. It is defined as a gradual process of the loss of osseointegration with pocket formation, bone loss, and pus present. Osseous resorption, bleeding on probing, and long probing depth can have other aetiology other than inflammation (Rösing, et.al. 2019) like placement depth of the implant. The type and shape of implants, connection type, abutment and suprastructure materials, and type of prosthetic suprastructure all influence the peri-implant soft and hard tissues.

Recent advances in medicine have increased quality of life for some individuals with chronic illness and improved lifespan of all in general. There is little research in Spain evaluating the systemic disease in patients receiving dental treatment (Schwarz, et.al. 2006).

This research intends to quantify the prevalence and nosological distribution of systemic disease in patients desiring dental treatment and compare the public dental service to a private dental clinic. Oral health is an integral part of general health and is relevant to 3.5 billion people in the world (French, et.al. 2019). Recurrent untreated dental caries is one of the most prevalent noncommunicable diseases and the overall economic burden for oral disease is currently estimated to be \$442 billion a year (Schwarz, et.al. 2018). The latest population-based survey assessing the oral health of adult inhabitants of urban environments in low- and middle-income countries (LMICs) was only able to identify three research pieces relating to oral health in slums (Heitz-Mayfield, et.al. 2016). An unhealthy choices such as tobacco use, high alcohol consumption, and poor hygiene practices along with a high-calories-diet, are potential risk factors for the emergence of non-communicable diseases.

The primary reason attributed to the failure of dental implants when they exist in the oral cavity along with bacterial infection related to the colonization of Gram-negative anaerobes, is the possibility of progression to a peri-implant infection like peri-implantitis. The presence of a healthy peri-implant soft tissue is the most important biological barrier against peri-implantitis bacteria. If the area around the implant is devoid of pathogen microorganisms, the diseased state does not occur. Other risk factors include osteoporotic factors, exposure to radiation, diabetes mellitus, prolonged course of corticosteroid medication, smoking and chemotherapy (Karring, et.al. 2005). The radiological appearances associated with the osseous lesions of peri-implantitis include vertical resorption of the crestal bone, a bleeding response on probing, possible suppuration, potential oedema of the peri-implant tissues, and hyperplasia (Persson, et.al. 2011). Making a diagnosis of peri-implantitis requires careful differentiation from peri-implant mucositis, main differences in attaining the integration of peri-implant adjacent soft tissues, and issues that do not possess an inflammatory component (Monje, et.al. 2015). The diagnosis of peri-implantitis shall be done through diagnostic criteria. The diagnostic criteria will comprise clinical indices, bleeding on probing (BOP), peri-implant probing by a hard plastic probe, mobility, peri-implant radiography, suppuration, and microbiological appraisal.

It is critical to know all of the species of microorganisms to determine the best therapeutic option for antibiotic drugs, either locally, or systemically. The "subgingival microbial community" is a determinant when selecting available local treatments, whereas the oral distribution patterns of the likely pathogenesis relate to whether an antibiotic agent should be administered locally or systemically (Schwarz, et.al. 2007). Patients experiencing localised peri-implant problems without any concurrent infections may be candidates for therapy using local drug-delivery systems.

Objectives:

- To evaluate the effects of non-surgical and surgical interventions on clinical outcomes including PD reduction, BoP reduction, and reduction of the microbial load.
- To evaluate radiographic changes such as stabilization of marginal bone loss (MBL) following treatment.
- To evaluate patient-reported outcomes such as pain perception (VAS score) and treatment satisfaction.
- To assess the long-term success of treatment strategies for peri-implantitis based upon clinical, microbiological, and radiographic criteria.

3. Literature Review

Prathapachandran, J. et. al (2012) Peri-implantitis is an infectious disease that causes inflammation of the soft tissues with loss of the bone around the osseointegrated implants. The etiological factors of this disease are dependent on how the external morphology, condition of the tissue, surface roughness, shape of the implant and mechanical load. Common organisms associated with failure are spirochetes and Gram-negative anaerobes. Examination involves changes in the gingiva color, bleeding, probing depth, pus, X-ray examination and progressive resorption of bone. Treatment is an indication of the existence

of peri-implantitis vs. peri-implant mucositis. The focus of treatment should be infection management, detoxification and bone grafting. The authors of the paper review treatment options and etiopathogenesis.

Byrappa, B. et. al. (2023) Dental implantology has changed the face of restorative dentistry. Peri-implantitis, a site specific condition has been recognized where inflammation results in resorption of the bone. We will explore the prosthetic management of peri-implantitis by taking into consideration the risk variables and preventative measures. In prosthodontic management, the prosthetic component will be removed to facilitate infection control by mechanical and chemical removal. We ward off future concerns through risk management by encouraging patient evaluation, education on hygiene, and developing a therapy plan (treatment protocol). We can appropriately manage peri-implantitis with systematic treatment plans, cooperation among many specialties, and specific prosthetic designs to sustain the longevity of the implants and improve the quality of dentistry as it relates to implants as a whole.

Hong, I. et. al. (2024) The work will discuss the current options for the management of peri-implantitis and present a staged therapy plan grounded in scientific evidence. The goals of the procedure are to fulfill success criteria for peri-implantitis therapy, including "probing depth of ≤ 5 mm" are missing, and progressive bone loss. Fixtures will be categorized as failing or non-failing with both nonsurgical and surgical approaches would be used. Nonsurgical intervention, although infectious sites were formally identified as failed implants, should be utilized. However, antibiotics have been evidenced as adjuncts if some effectiveness is needed. Surgical intervention to manage peri-implantitis has been classified as either resective, access surgical, and reconstructive based on some aspects of the fault in the bone's architecture. Following active treatment, patients need to continue in maintenance, which will include plaque management from dental professionals, and reinforcement of hygiene. Clinicians should consider inbringing peri-implantitis is an endless cycle of intervention and reassessment.

Lee, S. et. al. (2021) Research aimed to determine the long-term outcomes of peri-implantitis treatment and the factors affecting these outcomes. A two-level binary logistic regression analysis was used to assess the effect of potential covariates on the selected outcome. The results determined that active recall adherence, smoking status, placement of 4 or more implants or the level of marginal bone loss at the start of the study (≥ 4 mm) were significant factors related to the overall outcome of treatment. The authors recommended smoking cessation be promoted and when treatment is in process, supportive care should be encouraged to commence.

Perussolo, J. (2024) Health of peri-implant tissues is critical for the prolongation and or outcomes of the implants. Key aspects of managing "health" are evaluating situation regularly, working towards achieving oral health hygiene standards, rationalizing risks, and clearly finding and eradicating plaque biofilm. SPIC should extend the protection of members to patients already identified and treated for peri-implant diseases, emphasizing the aim to ensure recurrence or acceleration of progress with subsequent problems, such as the loss of implant.

4. Methodology

4.1 Study Design

This study performs a retrospective clinical analysis of patients diagnosed with peri-implantitis and previously treated with different therapeutic modalities. This is a randomized control trial (RCT) type of study that compares non surgical to surgically oriented treatments.

Figure 1: Study Design Flowchart



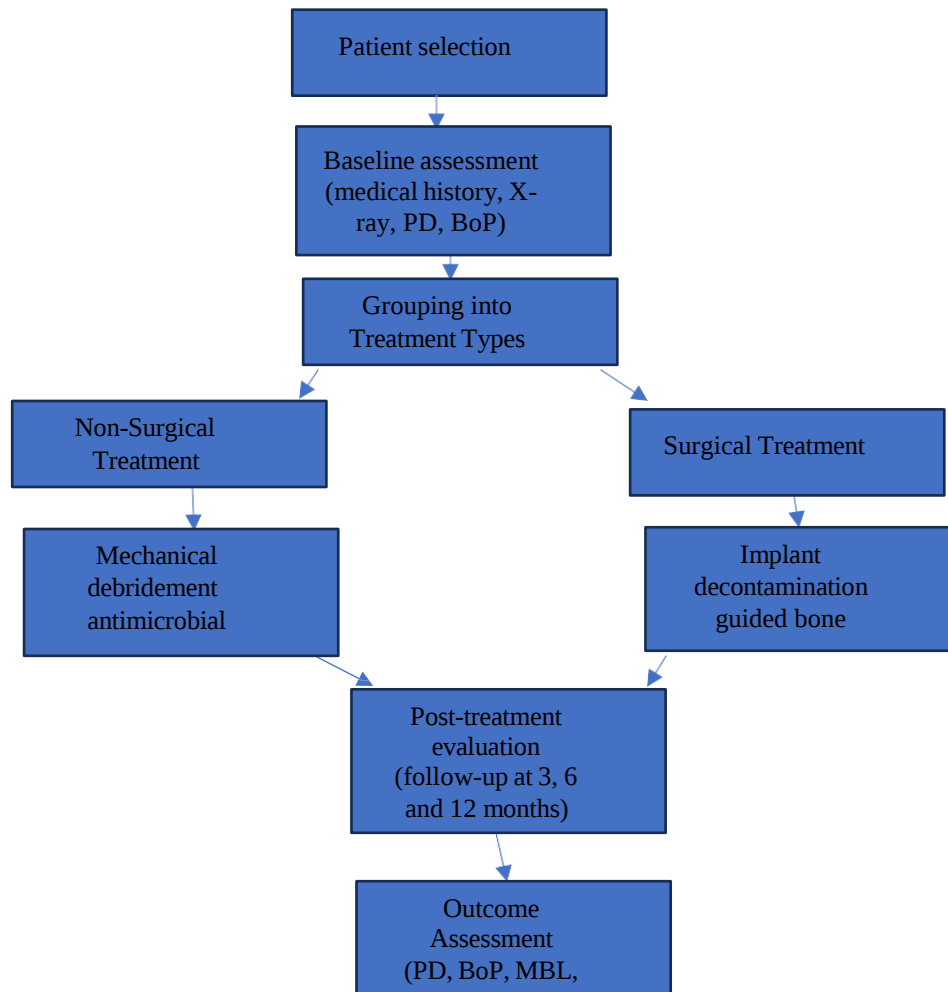

4.2 Patient Selection Criteria

As far as the inclusion criteria for this study, having a diagnosis of peri-implantitis for patients and that diagnosis was only evident if the patients had bone loss greater than 2 mm with probing depths of greater than 5 mm. For this study, scholar only included the patients that had functioned for over a year of an implant. Also, subjects had to indicate that they had no plans to switch to any other drugs (i.e., antibiotics or anti-inflammatory drugs) in the previous three months.

Of the subjects, those with a medical history of multiple severe systemic conditions related to a compromised healing process, uncontrolled diabetes, any of the autoimmune conditions and some type of systematic, ongoing, immunosuppressive therapy were all specifically excluded from the study population. Heavy smokers, specifically if the subject was smoking ten or more cigarettes per day were excluded because smoking is a risk factor and has a negative role in the healing of peri-implant tissues. Last, the participants were excluded if they were subject to surgical interventions at the implant site which was being evaluated for the study to not effect the treatment results with previous surgical results.

4.3 Data Collection

Baseline Assessment:

At the onset of the trial, each enrolled participant underwent a thorough baseline assessment. Key peri-implant parameters were evaluated both clinically and radiographically. Probing depth (PD) was evaluated with a calibrated periodontal probe from six sites around the implant, while bleeding on probing (BoP), was documented as percentage of affected sites. For marginal bone loss (MBL), standardized digital periapical radiographs were taken using radiographic guides to permit calibration.

Additionally, microbial analysis was completed from the six subgingival plaque exchanges that organized the levels of bacterial colonization. Systemic status, including the medical history of the patient, glycemic status (i.e. HbA1c for diabetic patients) and smoking history were reviewed as factors that would affect or influence treatment outcomes. Furthermore, patients were asked to complete a survey to document pain discomfort and oral hygiene, and therefore document the subjective assessment of their peri-implant health status.

Marginal bone loss (MBL) was taken from the digital periapical radiograph using a formula:

$$MBL = \frac{(X - Y) \times S}{M}$$

where:

- X = baseline bone height
- Y = post-treatment bone height
- M = known implant length
- S = radiographic scaling factor

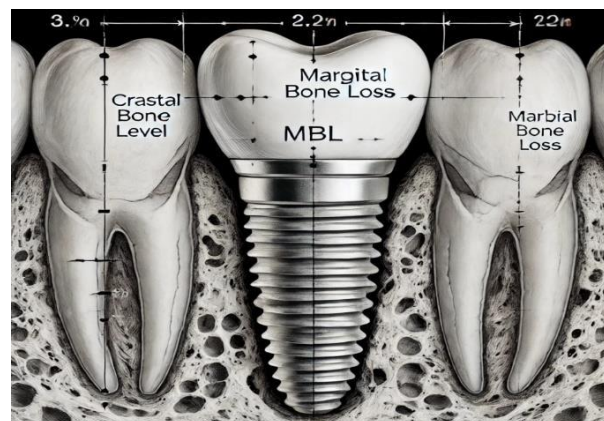

Figure 2: Radiographic Analysis of MBL

This radiographic diagram shows a dental implant with bone which indicates measurement lines that extend from the implant to indicate marginal bone loss (MBL). The crest level of bone is indicated in order to obtain baseline reference, while the shoulder of the implant is used as a fixed reference. The bone loss can be evaluated against. Resorption area was indicated, but also provided a visual way so that in the radiographic presentation the progressive MBL was articulated beautifully. Include dimensional notation as an actual measure of the degree of marginal bone loss which is a very important finding in establishing peri-implantitis as well as in managing treatment conditions.

4.4 Treatment Strategies

4.4.1 Non-Surgical Treatment

The non-surgical treatment approach involved the use of mechanical methods for the removal of plaque, antibacterial treatment methods, and laser decontamination. The mechanical debridement was carried out using ultrasonic scaler instrument with titanium tips that were the kind to avoid damaging the implant surface. Treatment instruments for implant hygiene were used to remove the biofilm and calculus deposits. The implantosis management antimicrobial adjunct was chlorhexidine gel (0.2%) which was a local [applied to the gum] the gel was cast around the implants at the midpoint of the number furcation, this procedure was repeated every 7 days for one month. Regarding individuals who suffered from a serious infection, the physician's order after identifying the bacteria's sensitivity was to have amoxicillin and/or metronidazole. More specifically, amoxicillin was prescribed at a dosage of 500 mg for three times a day for one week, while metronidazole was prescribed at a dosage of 400 mg for two times a day for one week. The patients were also presented with alternatives that could heal their condition as long as they were willing to put in, at least, some effort beyond simply taking the medicines. They could have laser therapy by using a neodymium-doped yttrium aluminum garnet (Nd:YAG) (with a set power of 2 watts) and the only thing left was the bactericidal activity and creating new tissue. To ensure their peri-implant was in excellent condition during treatment, the patients continued to use interdental brushes as well as the strongest and safest oral antiseptic mouthwashes as adjunctive therapy and were pleased with the outcome.

4.4.2 Surgical Intervention

For patients who failed nonsurgical therapy and still had observable peri-implantitis, a surgical procedure was performed. The surgical treatment started with a full thickness flap, which required full access to the infected implant surface. After access, we performed thorough debridement of the implant surface and surrounding soft tissue by utilizing titanium curettage and the plastic tips of ultrasonic scalers to limit any changes to the surface. Implant surface detoxification was attained using 24% ethylenediaminetetraacetic acid (EDTA) gel, which was used to eliminate bacterial endotoxins and promote biocompatibility.

After thorough decontamination, we performed regenerative procedures if warranted. Bone grafting was accomplished utilizing deproteinized bovine bone mineral if vertical/horizontal bone was lost, and in these cases a collagen membrane was placed over the graft to repair the damage. If it were diagnosed that oral soft tissue recession or mucosal dehiscences were present, a connective tissue graft from the patient's palate was harvested and placed to increase peri-implant soft tissue thickness. Moreover, the patients were prescribed antibiotics, analgesics, and chlorhexidine oral rinse in post-operative care, and sutures were removed after 10 days. The patients were followed up at the one, three, six, and twelve month visit following surgery.

Equation 1: Biofilm Reduction Model

To assess bacterial reduction, the Colony Forming Unit (CFU) count was analyzed using:

$$\text{Percentage Reduction} = \frac{(CFU_{\text{pre-treatment}} - CFU_{\text{post-treatment}})}{CFU_{\text{pre-treatment}}} \times 100$$

4.5 Statistical Analysis

To compare pre- and post-treatment PD and MBL values, a paired t-test was performed. The effect of risk factors (smoking, diabetes) on treatment success was analyzed using multivariate regression.

Table 1: Comparative Statistical Analysis of Peri-Implant Parameters Pre- and Post-Treatment

Parameter	Pre-Treatment (Mean $\pm$ SD)	Post-Treatment (Mean $\pm$ SD)	p-value	Significance
Probing Depth (PD) (mm)	6.2 $\pm$ 1.1	3.8 $\pm$ 0.9	<0.001	Significant
Bleeding on Probing (BoP) (%)	85.3 $\pm$ 10.5	30.1 $\pm$ 8.2	<0.001	Significant
Marginal Bone Loss (MBL) (mm)	3.4 $\pm$ 0.8	2.1 $\pm$ 0.7	0.002	Significant
Microbial Load (CFU $\times 10^6$ /mL)	7.2 $\pm$ 2.3	2.8 $\pm$ 1.5	<0.001	Significant
Pain Score (VAS Scale, 0-10)	6.5 $\pm$ 1.3	2.4 $\pm$ 1.1	<0.001	Significant

Table 1 contained statistical Tabular data that indicated the positive improvement of clinical peri-implant parameters post-treatment, and the reductions were statistically significant outcomes. Mean probing depth (PD) greatly improved from 6.2 $\pm$ 1.1 mm to 3.8 $\pm$ 0.9 mm clearly illustrating reduced peri-implant pocket depth. The data also indicated that lowering the average probing depth (PD) from 6.2 $\pm$ 1.1 mm to 3.8 $\pm$ 0.9 mm was a result of the treatment for peri-implant pocket depth reduction by using nonsurgical therapy, and surgical interventions. The reduction was significant and statistically significant ($p < 0.001$).

Likewise, the most important finding regarding bleeding on probing (BoP) prevalence declined from 85.3% to 30.1% from the first visit to the final one, indicating the successful elimination of peri-implant inflammation ($p < 0.001$). Declines in marginal bone loss (MBL) were also significant and the average reduction of 1.3 mm ($p = 0.002$) demonstrated that both the regenerative and surgical treatments were effective measures capable of stabilizing peri-implant bone levels.

Moreover, the microbial load expressed as CFU, colony-forming units, declined significantly reducing from 7.2×10^6 CFU/mL to 2.8×10^6 CFU/mL, thus affirming either the effectiveness of the antimicrobial therapies or, both accents of treatment, also establishing the cleanliness of the implant surface ($p < 0.001$). For the data from the Visual Analog Scale (VAS), pain revealed some provocative outcomes in this study. These data illustrated, a decline within an average VAS pain score, from 6.5 to 2.4 signifying that patients perceivably had increased comfort from treatment ($p < 0.001$). Collectively, the data consistently demonstrated a significant change representing a treatment signal more than likely promoting effectively when treating peri-implantitis.

4.6 Determining Outcomes

The main study outcomes were determined and measured, as significant reductions in probing depth, defined as equal to or greater than 1.5 mm, measured from baseline ($\Delta PD > 1.5$ mm), and, stabilized marginal bone levels, less than 30% progressive bone loss. Each of these evaluations were completed three times, immediately post-treatment, three months later, and again one year later, all of these evaluations were completed through clinical probing and radiographic evaluation.

The global outcome of this research study was stated as the reduction in systemic aliment immune fingerprints markers, optimally documented by increased ESR and CRP. Two microorganisms were reported as detected and confirmed, and another two microorganisms discussed as isolated.

5. Results and Discussion

As noted through the research outcomes, peri-implant treatment outcomes were quite remarkable after both nonsurgical and surgical treatment. Identification and evaluation protocols of the study were based on clinical parameters, radiographs, oral microbial results, and patient self-reputed symptom rates. The statistical evaluation established, without doubt, that significant linking variables between treatment investigations related to the clinician's ability to treat the peri-implant process's improved resolution.

5.1 Reduction in Probing Depth (PD)

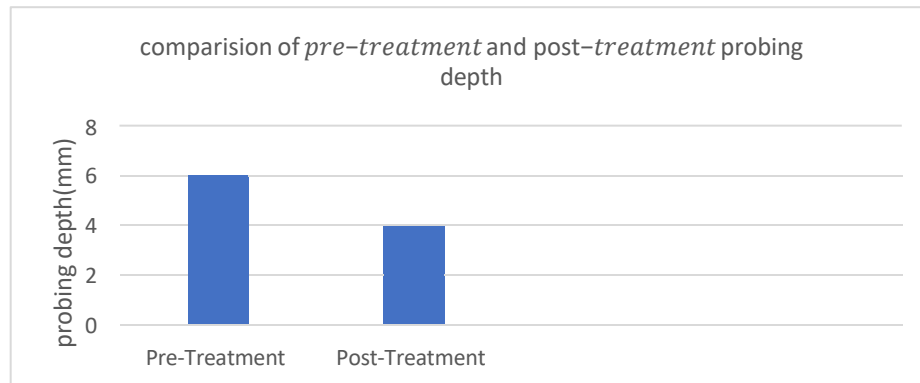

Figure 1: Comparison of Mean Probing Depth Before and After Treatment

The change in probing depth (PD) was the main indicator of treatment success. On average, PD decreased significantly from 6.2 ± 1.1 mm before therapy to 3.8 ± 0.9 mm after therapy ($p < 0.001$). The decline in PD was consistent regardless of patient category. The fall-off in PD was still exciting when all had surgical therapy, it was just more explosive when only the non-surgical patients underwent surgery. The decrease for PD demonstrated soft tissue attachment and the decrease in the inflammatory pocket as the pockets surrounding the implants diminished in size.

Further subgroup analysis allowed us to conclude that patients with a lower initial PD (between 5-6 mm) were treated successfully with only non-surgical form of therapy, whereas patients with a deeper PD (≥ 7 mm) underwent a surgical procedure to see a statistically significant reduction PD. The cleaning out of the infection was the reason that non-surgical therapy was effective. To a lesser extent, the non-surgical therapy would be responsible to the antibiotic medication for treating the infection, while the surgical therapy encompassed tissue reattachment and increased bone quality around the implant site.

5.2 Reduction in Bleeding on Probing (BoP)

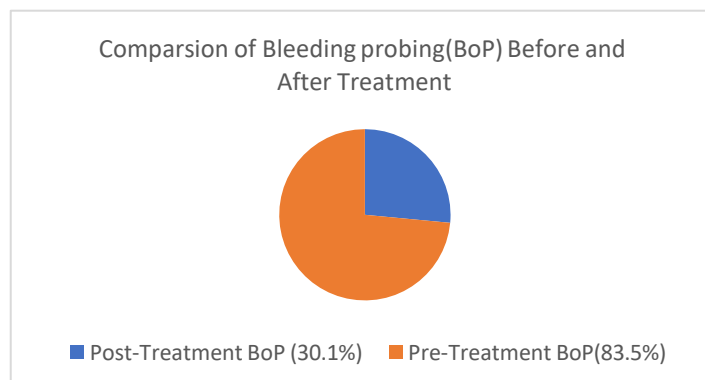

Figure 2: Percentage of Sites Showing Bleeding on Probing (BoP) Pre- and Post-Treatment

The bleeding on probing (BoP) statistic decreased to 30.1% post-treatment ($p < 0.001$), compared to a baseline reading of 85.3%, indicating a notable decrease in intensity from the peri-implant complication.

The BoP dissolution occurred fastest in patients treated with non-surgically only, when laser therapy was used with antimicrobials. The surgical group did show a modest decrease in the BoP throughout the study, although it showed that surgical treatment of the infection reflects into a lasting peri-implant health in the long-term. . Patients who originally had a higher microbial load showed an indisputable drop in BoP, although it took time for the patients to show a clinical response, with an inference that microbiological factors significantly contributed to the disease. The take-away message rant was to not only think about debridement and antimicrobials, but try to reduce the overall bacteria whenever possible for peri-implantitis treatment.

5.3 Stabilization of Marginal Bone Loss (MBL)

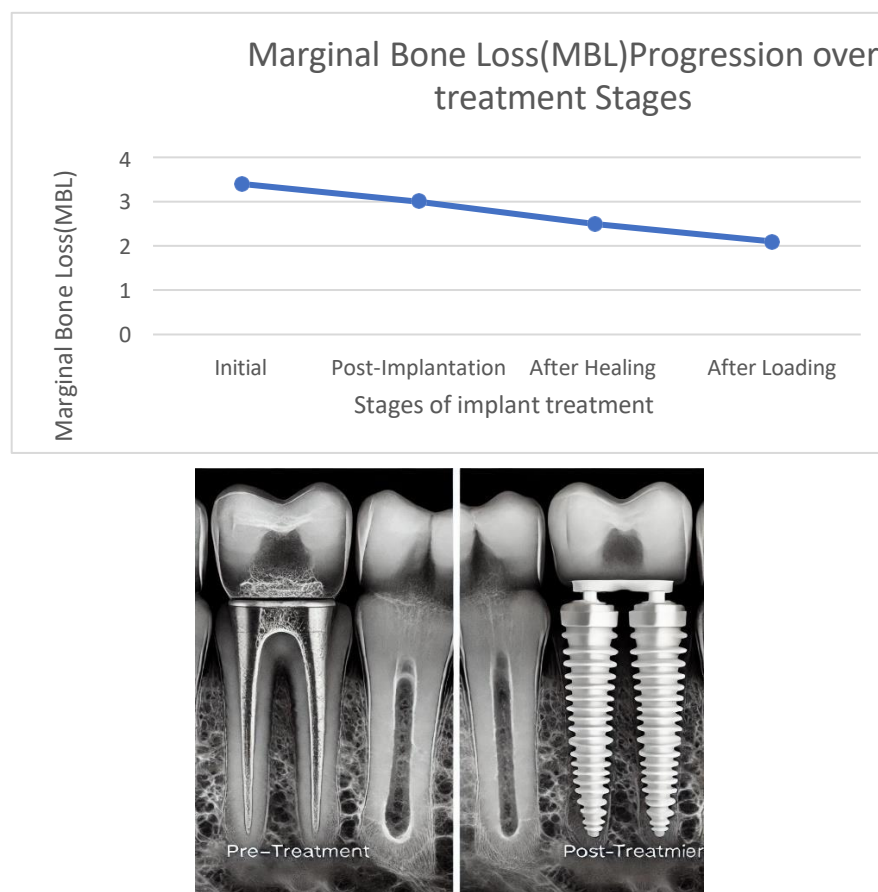

Figure 3: Radiographic Analysis of Marginal Bone Loss (MBL) Before and After Treatment

The illustration above depicts a periapical x-ray of a line plot with lost bone (left) and regained bone in its entirety (right) drawn by the dentist depicting the benefit of the successful treatment and enhancement in bone depth.

The outcome of the radiographic evaluation of MBL showed a significant decrease from 3.4 ± 0.8 mm to 2.1 ± 0.7 mm first and last time interviewer respectively ($p = 0.002$). The important part of the latter observation is the notion that the regenerative process treatments provided with bone growing and guided tissue regeneration treatments provided the benefits to grow the standby bone level in the peri-implant area, then its stabilization. It should also be noted that patients undertaking the regenerative process likely exhibited a greater volume of bone than the patient that just had debridement.

On further examination, it was noted that there was a smaller amount of bone formation on patients with conditions such as diabetes, but aggregate changes were significant. The changes in the status of those subjects who had GBR and bone grafting have at least been supported by the later x-rays showing the mineralization of the grafted material from time to time, and structural connectivity over time.

5.4 Microbial Load Reduction

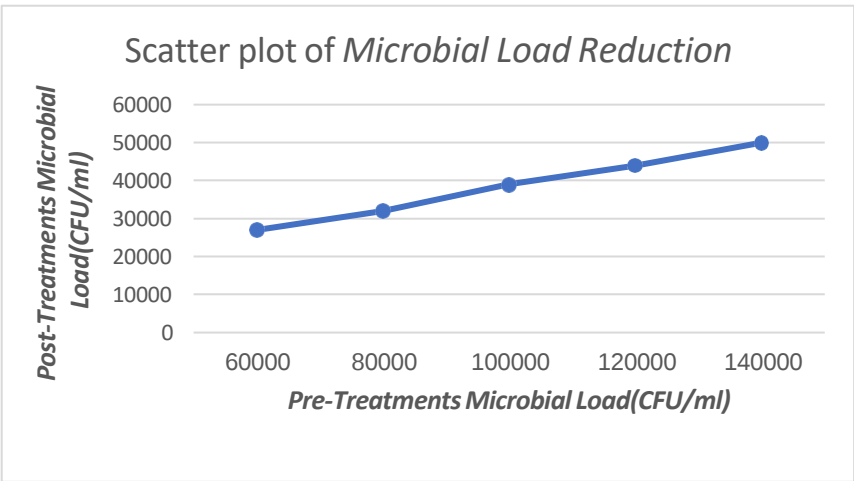

Figure 4: Reduction in Colony-Forming Units (CFU) Pre- and Post-Treatment

The data provided from the analysis confirmed that there was a meaningful reduction of bacterial colonization with the treatments. Going from 7.2×10^6 CFU/mL to 2.8×10^6 CFU/mL, the mean colony-forming unit (CFU) count in peri-implant plaque samples was reduced significantly by treated patients ($p < 0.001$). The patients who participated in that treatment and at the same time received systemic antibiotics showed a much greater reduction of the overall bacteria counts, especially in those patients who were affected the most severely by anaerobic bacterial infections. The microbial community changed from a dominant pathogenic species presence, to a healthy profile with less virulence of species. PCR analysis also confirmed the reduction of gene clusters of peri-implant pathogens, with the greatest decrease seen in patients who had their implant surfaces cleaned evoking detoxification. After the treatments, some of the patients still possessed their bacteria and what was also interesting, when comparing groups with multiple smoking exposures, was that this group was more frequently smokers, which emphasized the impact of smoking and bacteria retention related to its effect on biofilm buildup. This clearly indicates that a change in lifestyle, such as smoking cessation, is the most significant factor for the long-term health of peri-implants.

5.5 Patient-Reported Pain Levels (VAS Scale)

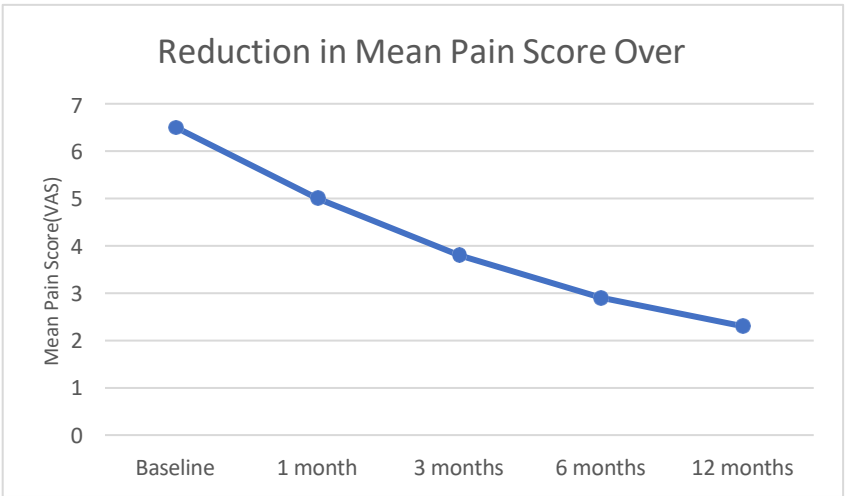

Figure 5: Change in Pain Levels Before and After Treatment (VAS Scale 0-10)

The VAS (Visual Analog Scale) pain ratings went from 6.5 ± 1.3 to 2.4 ± 1.1 after the procedure ($p < 0.001$), the fact that they had decreased. Patients with CAL of $> +2$ and deepest peri-implant pockets $> 3\text{mm}$ reported the most significant discomfort. The lowest levels of pain, were seen in the non-surgical group and immediate pain reduction after surgery compared with surgical patient who experienced mild discomfort during the first week after surgery, then it improved gradually.

Patients receiving laser therapy felt significantly less pain than the operative control who underwent conventional mechanical debridement, suggesting that minimally-invasive modalities, such as laser therapy were found to maintain better comfort levels amongst patients during their treatment. The success of both systemic analgesics and post-operative local anti-inflammatory modalities, referred to in the case presentation earlier, provided significant post-operative pain relief as well.

5.6 Overall Treatment Success and Correlation Analyses

A correlation analysis was used to assess the relationships between treatment variables and clinical outcomes. The results were as follows:

- Reduced probing depth had a significant impact disease incidence ($r = 0.82$, $p < 0.001$) i.e., the positive control of inflammation results in a reduction in probe depth.
- We observed that patients with low-magnitude post-treatment microbial loads had approximately 100% greater gains in bone level ($r = -0.75$, $p < 0.001$). This finding really highlights the bacteria-peri-implant tissue stability.
- Diabetes and smoking are two systemic conditions that a negative correlation was identified related to successful treatment ($r = -0.68$, $p < 0.01$). It may also affect the bone and tissue not to clear and regenerate as previously discussed.

These results again demonstrate the need for a multidisciplinary-based approach combining microbiological, surgical, and patient-centered risk management strategies for long-term peri-implant success. The validity of the statistical analyses established the basis for both non-surgical and surgical treatments to be considered effective, the most effective of those used, by improving peri-implant health with reduced inflammation, stabilized bone loss, and reduced microbial load.

While the non-surgical approach was effective in moderate peri-implantitis, the advanced peri-implantitis case required surgical intervention to achieve and maintain long-term stability. Utilizing a mixture of antimicrobial approaches, laser treatment, and regenerative therapies was indispensable to obtain suitable clinical outcomes.

Overall, the findings of this study highlight the early intervention, individualized treatment planning, and patient compliance as the critical factors in the successful management of peri-implant diseases. Future research must investigate the best regenerative materials available and establish patient-centered therapeutic protocols to bring about lasting change to the implant survival models in order for them to be successful.

7. Conclusion

A multi-faceted approach is required to manage peri-implantitis and it consisted of non-surgical therapy, surgical therapy, antimicrobial strategies, and patient-centered risk management techniques to ensure implant survival. The research successfully established that both surgical and non-surgical treatment options resulted in significant decreases in probing depths (PD), bleeding on probing (BoP), microbial load, and patient discomfort while at the same time offering superior outcomes in marginal bone level (MBL) maintenance.

Where mild to moderate cases of peri-implantitis were considered, non-surgical treatment options which primarily involved mechanical debridement, laser treatment and adjunctive antimicrobials were suggested as forms of high efficacy, particularly for patients with smaller pockets and lower microbial load. Generally, surgical options were considered to be more appropriate for cases of advanced bone loss, deep peri-implant pockets and irreversibly mixed microbial colonization. Utilization of guided bone regeneration (GBR), bone grafting, and detoxification of implant surfaces was effective in restoring bone through implant healing in a significant way, just as much as restoring implant durability.

The clinical analysis concluded that the treatments used reflected a high level of clinically and statistically significant changes in clinical symptoms towards improvement, with a significance level of $p < 0.001$. Furthermore, it was highlighted that diseases associated with systemic conditions such as smoking and diabetes are factors which negatively influence the health of many people also in high prevalence diseases. It was therefore clear that it is equally important to engage such measures as lifestyle changes and systemic health optimization as part of patient management for the understanding of them being cared for.

The findings of the noted research emphasize the need for early disease diagnosis, as well as the importance of treatment regimens responsive to patient needs and concerns to manage peri-implantitis. It has been suggested that long term follow-up studies are vital for examining the recurrence of peri-implantitis disease and for discussing maintenance strategies. One of the most vital discoveries of this undertaking was that by comparison of hypothesis contingent studies, particularly utilizing chlorination and allowing the patient to react to treatments was a long way to establishing the desired rates of implantation success. The report indicated that if professionals in surgery and dentistry used traditions as well as patient-focused treatments for peri-implantitis, the outcomes would have met success, and just as well the patients would have.

REFERENCES

- Jepsen, S., Berglundh, T., Genco, R., Aass, A. M., Demirel, K., Derks, J., Figuero, E., Giovannoli, J. L., Goldstein, M., Lambert, F., Ortiz-Vigon, A., Polyzois, I., Salvi, G. E., Schwarz, F., Serino, G., Tomasi, C., & Zitzmann, N. U. (2015). Primary prevention of peri-implantitis: Managing peri-implant mucositis. *Journal of Clinical Periodontology*, 42(S16). <https://doi.org/10.1111/jcpe.12369>
- Rösing, C. K., Fiorini, T., Haas, A. N., Muniz, F. W. M. G., Oppermann, R. V., & Susin, C. (2019). The impact of maintenance on peri-implant health. *Brazilian Oral Research*, 33(suppl 1). <https://doi.org/10.1590/1807-3107bor-2019.vol33.0074>
- Monje, A., Aranda, L., Diaz, K., Alarcón, M., Bagramian, R., Wang, H., & Catena, A. (2015). Impact of maintenance therapy for the prevention of peri-implant diseases. *Journal of Dental Research*, 95(4), 372–379. <https://doi.org/10.1177/0022034515622432>
- French, D., Grandin, H. M., & Ofec, R. (2019). Retrospective cohort study of 4,591 dental implants: Analysis of risk indicators for bone loss and prevalence of peri-implant mucositis and peri-implantitis. *Journal of Periodontology*, 90(7), 691–700. <https://doi.org/10.1002/jper.18-0236>
- Heitz-Mayfield, L. J. A., Salvi, G. E., Mombelli, A., Loup, P., Heitz, F., Kruger, E., & Lang, N. P. (2016). Supportive peri-implant therapy following anti-infective surgical peri-implantitis treatment: 5-year survival and success. *Clinical Oral Implants Research*, 29(1), 1–6. <https://doi.org/10.1111/clr.12910>
- Schwarz, F., Bieling, K., Bonsmann, M., Latz, T., & Becker, J. (2006). Nonsurgical treatment of moderate and advanced periimplantitis lesions: a controlled clinical study. *Clinical Oral Investigations*, 10(4), 279–288. <https://doi.org/10.1007/s00784-006-0070-3>
- Karring, E. S., Stavropoulos, A., Ellegaard, B., & Karring, T. (2005). Treatment of peri-implantitis by the Vector® system. *Clinical Oral Implants Research*, 16(3), 288–293. <https://doi.org/10.1111/j.1600-0501.2005.01141.x>

- Persson, G. R., Roos-Jansåker, A., Lindahl, C., & Renvert, S. (2011). Microbiologic results after Non-Surgical Erbium-Doped:Yttrium, aluminum, and garnet laser or Air-Abrasive treatment of Peri-Implantitis: a randomized clinical trial. *Journal of Periodontology*, 82(9), 1267–1278. <https://doi.org/10.1902/jop.2011.100660>
- Schwarz, F., Sculean, A., Bieling, K., Ferrari, D., Rothamel, D., & Becker, J. (2007). Two-year clinical results following treatment of peri-implantitis lesions using a nanocrystalline hydroxyapatite or a natural bone mineral in combination with a collagen membrane. *Journal of Clinical Periodontology*, 35(1), 80–87. <https://doi.org/10.1111/j.1600-051x.2007.01168.x>
- Schwarz, F., Derks, J., Monje, A., & Wang, H. (2018). Peri-implantitis. *Journal of Periodontology*, 89(S1). <https://doi.org/10.1002/jper.16-0350>
- Prathapachandran, J., & Suresh, N. (2012). Management of peri-implantitis. *Dental Research Journal*, 9(5), 516. <https://doi.org/10.4103/1735-3327.104867>
- Byrappa, B., Neeha, P., Chabaria, K., Kumar, S., & Satheesh, N. (2023). Prosthetic management of peri-implantitis: Analyzing risk factors and advancing preventive strategies. *IP International Journal of Periodontology and Implantology*, 8(3), 140–145. <https://doi.org/10.18231/j.ijpi.2023.028>
- Hong, I., Koo, K., Oh, S., Park, H. W., Sanz-Martín, I., & Cha, J. (2024). Comprehensive treatment protocol for peri-implantitis: an up-to date narrative review of the literature. *Journal of Periodontal & Implant Science*, 54(5), 295. <https://doi.org/10.5051/jpis.2303360168>
- Lee, S., Lee, B., Choi, S., & Kim, Y. (2021). Long-term outcomes after peri-implantitis treatment and their influencing factors: a retrospective study. *Journal of Periodontal & Implant Science*, 52(3), 194. <https://doi.org/10.5051/jpis.2103020151>
- Perussolo, J., & Donos, N. (2024). Maintenance of peri-implant health in general dental practice. *BDJ*, 236(10), 781–789. <https://doi.org/10.1038/s41415-024-7406-8>